



## Rapid fire case presentation session: ISO Siena, Italy - Tuesday June 26, 2007

Opening comments: Conference rules: Jerry Shields

### Orbit 1:

Moderators: Jerry Shields and Hayyam Kiratli

David Abramson	17 year-old with subacute proptosis. What approach?
Seymour Brownstein	Orbital unknown
Hind Alkatan	Orbital tumor in a 9 month old
Azza Maktabi	Solitary neurofibroma
Atsushi Azumi	Giant cell angiofibroma
Mordechai Rosner	Mystery case. orbital mass in 3 month old

### Orbit 2:

Moderators: Tero Kivela and Ralph Eagle

Akihiro Kaneko	Lacrimal gland carcinoma after 50 years
Jonathan Kim	Primary orbital melanoma and melanocytosis
Clare Stannard	Sturge Weber syndrome. Unusual occurrence
Maria Manquez	27 year old with orbital bone defect
Carlos Bianciatto	3 month old with hypotropia and orbital mass

### Eyelids:

Moderators: Stefan Seregard and Seymour Brownstein

Bitá Ismaeli	Eyelid mass and pre-auricular lymph node
de Wolff-rouendaal	Lateral canthal lesion, orbital invasion
Brian Marr	Mystery case. Eyelid lesion
Jacob Pe'er Shahar Frenkel	Eyelid tumor
Karin Löffler	Unusual eyelid lesion



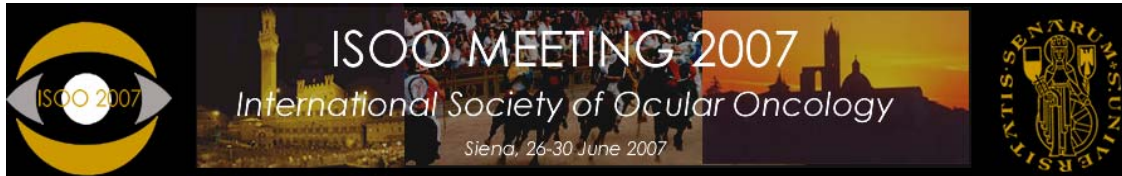

### **Conjunctiva:**

**Moderators:** Jacob Pe'er and Bitu Esmaeli

Daniel Briscoe	Unknown. Limbal lesion
Nikolaos Bechrakis	Acute onset epibulbar tumor

### **Uveal melanoma 1:**

**Moderators:** Martine Jager and Rand Simpson

Priscilla Ballalai	Scleral thinning after plaque for choroidal melanoma
Fernando Arevalo	Subretinal pigment follow plaque for choroidal melanoma
Michael Giblin	Iris melanoma arising from melanocytoma
JD Grange	Mystery case. Vitelliform lesion outside posterior pole
Bertil Damato	Unknown
Short break	

### **Uveal melanoma 2:**

**Moderators:** Stefan Seregard and Evan Gragoudas

Mandeep Sagoo	Iris melanocytoma spawning ring melanoma
Virginia Torres	Unusual uveal melanoma
Miguel Materin	Iris melanoma
Rana'a Aljamal	21 year-old with choroidal melanoma while pregnant

### **Retinoblastoma:**

**Moderators:** Laurence Desjardins and Carol Shields

Carol Shields	4 year old with hearing loss and fundus lesion
Noel Horgan	Unknown
Minuro Furuta	Diffuse infiltrating retinoblastoma
Dan Gombos	RB bilateral group D. management
Cesare Pirondini	Bilateral RB groups E and C. management



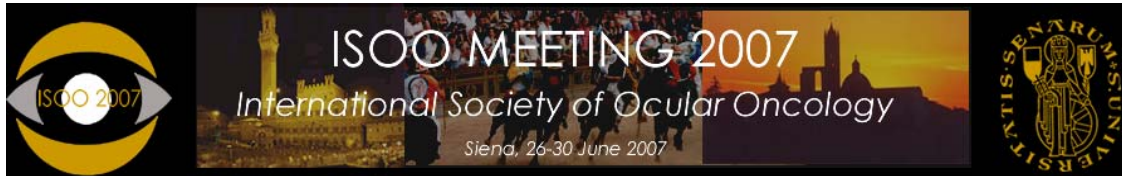

### **Other intraocular tumors 1:**

**Moderators: John Hungerford and David Wilson**

Jerry Shields	Unknown ciliary body mass
Arun Singh	Unknown. 65 year-old with choroidal mass
Vicky Dai	22 year-old with white fundus mass
Gregor Willerding	Adult ciliary body medulloepithelioma – 2 cases
Prithvi Mruthunjayo/ Tom Cummings	Unusual ciliary body mass

### **Other intraocular tumors 2:**

**Moderators: Bill Harbour and Katherine Paton**

Anna Furmanchuk	Intraocular acute lymphoblastic leukemia
William Harbour	Unknown atypical choroidal mass
Peter Lommatzsch	Unknown. Pigmented intraocular lesion with hemorrhage
Andrew Mis	Unknown. Optic disc lesion
Anning Chao	skin melanoma with unusual OCT findings

### **Other intraocular tumors 3:**

**Moderators: Arun Singh and Javier Elizalde**

Masood Naseripour	Juxtapapillary capillary hemangioma (hemangioblastoma)
Alena Furdova	Complicated ciliary body mass
Arman Masheyekhi	Unusual retinal tumor in a child
Hayyam Kiratli	Unknown

Additional cases for presentation if time permits

Jerry Shields. Closing comments